

FIG. 1

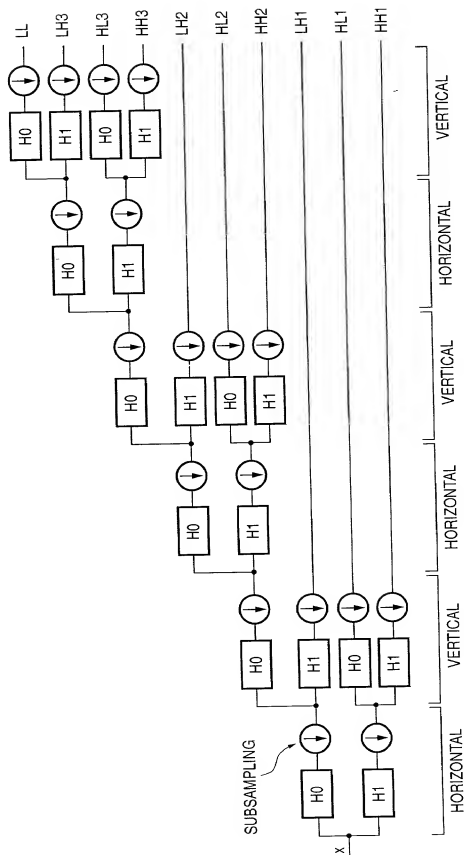

FIG. 2



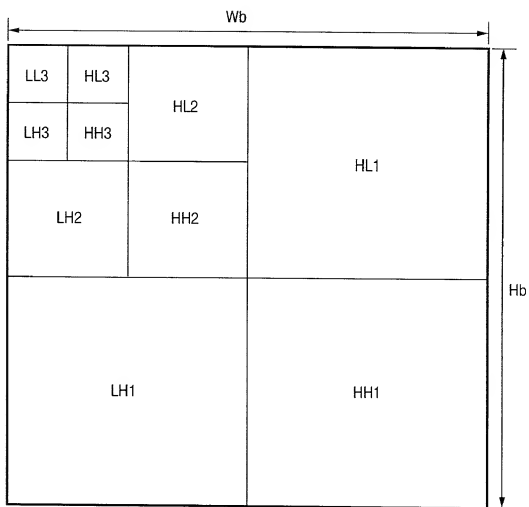

Case	Age	Sex	Occupation	Duration of illness	Site of lesion	Pathological changes	Microscopic findings	Diagnosis
1	45	Male	Farmer	10 years	Brain	Chronic	Microscopic findings	Chronic
2	55	Female	Housewife	5 years	Brain	Chronic	Microscopic findings	Chronic
3	65	Male	Teacher	15 years	Brain	Chronic	Microscopic findings	Chronic
4	75	Female	Retiree	20 years	Brain	Chronic	Microscopic findings	Chronic
5	85	Male	Farmer	25 years	Brain	Chronic	Microscopic findings	Chronic

FIG. 3

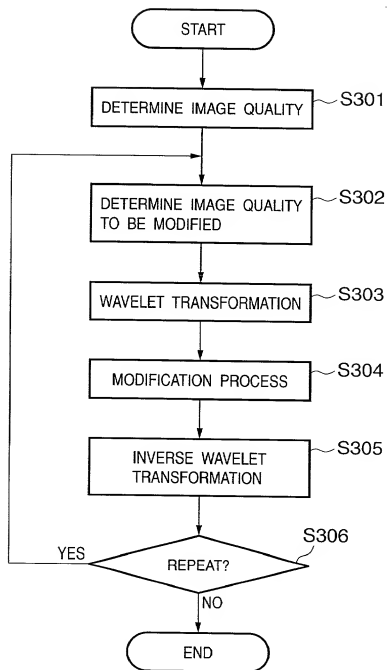

FIG. 4

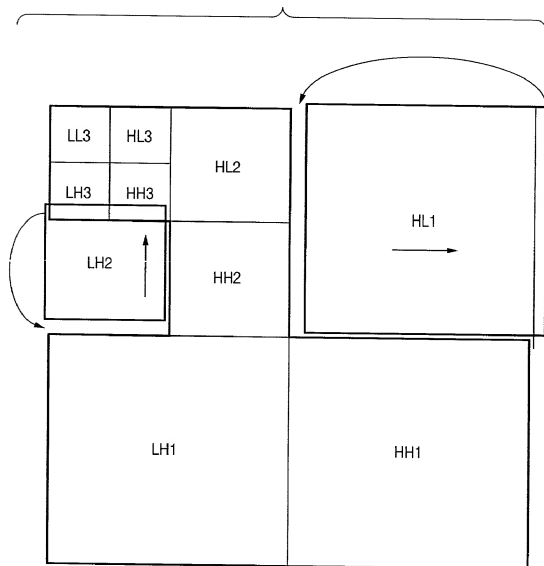

FIG. 5

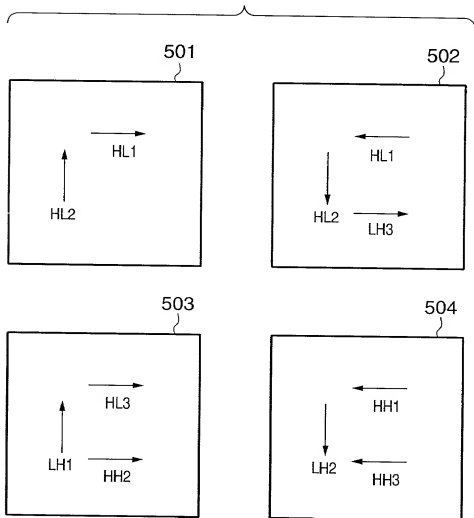

FIG. 6

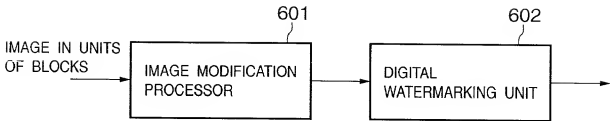

FIG. 7

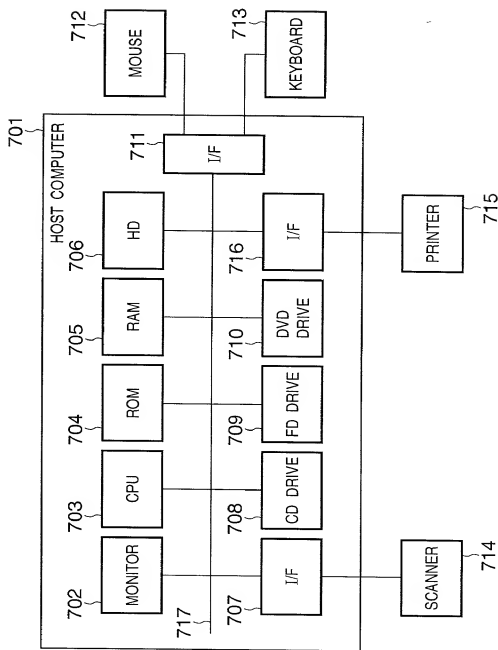

FIG. 8

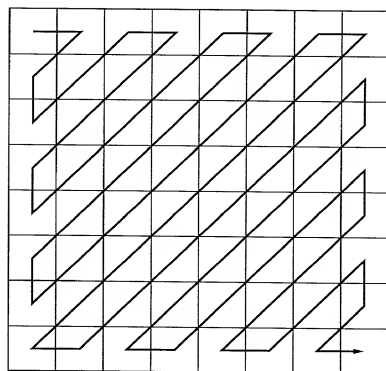

00967432-052101

FIG. 9

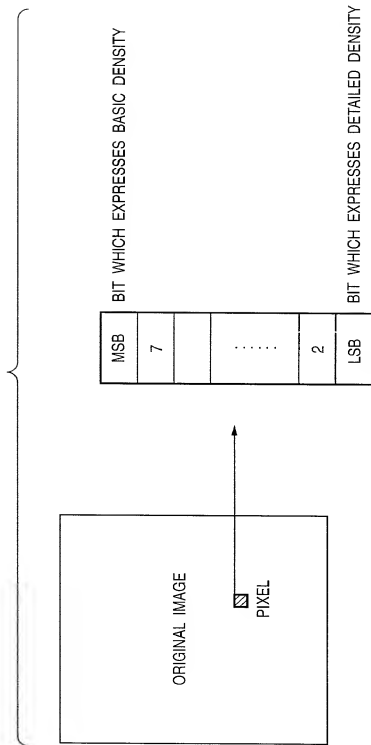

FIG. 10

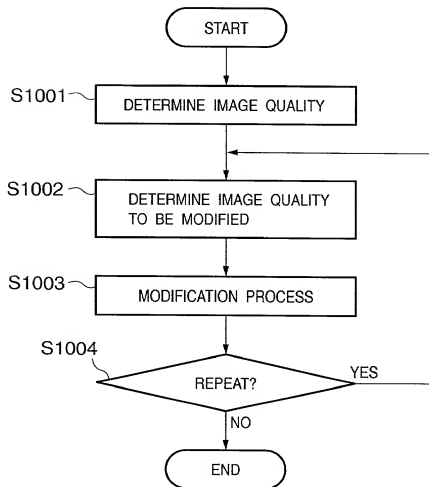

FIG. 11A **FIG. 11B**

FIG. 12A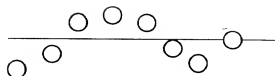 **FIG. 12B**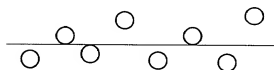 **FIG. 12C**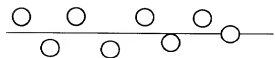 **FIG. 12D**